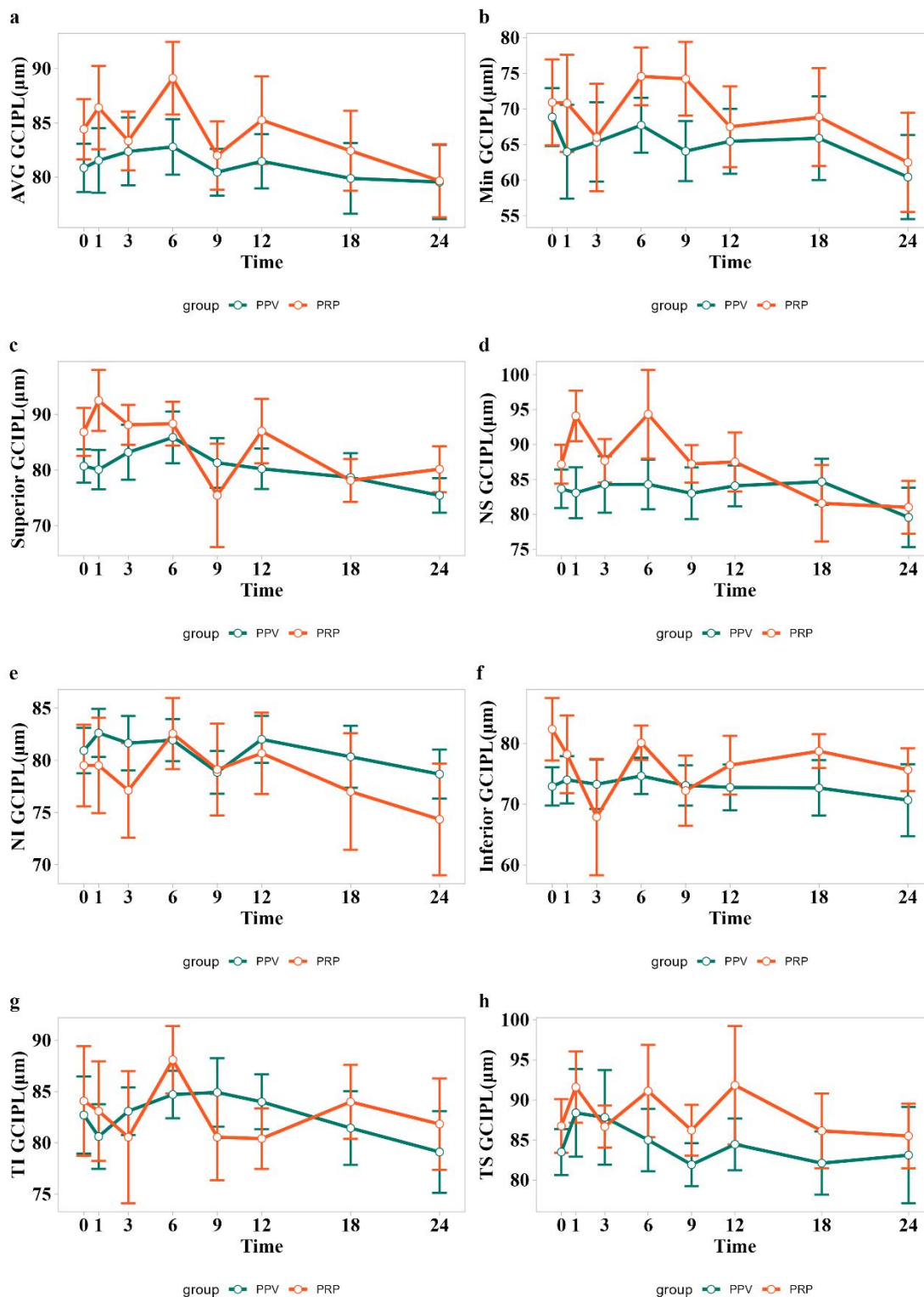




**Supplementary Figure S2. Changes of mGCIPL thickness in sNPDR patients with PRP and PPV.** (a) average mGCIPL thickness; (b) minimum mGCIPL thickness; (c) superior mGCIPL thickness; (d) superonasal mGCIPL thickness; (e) inferonasal mGCIPL thickness; (f) inferior mGCIPL thickness; (g) inferotemporal mGCIPL thickness; (h) superotemporal mGCIPL thickness.